#### ELLIS CLASS III FRACTURE – ROOT CANAL TREATMENT WITH COMPOSITE RESTORATION

#### PATIENT NAME – THARUN SAI 10 YEARS/ MALE

#### PRE OP

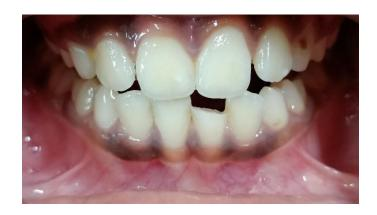

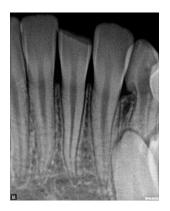

#### POST OP

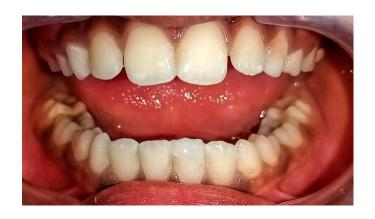

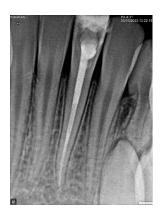

# CROSS BITE CORRECTION- HAWLEY'S WITH JACK SCREW IRT 21 AND POSTERIOR BITE PLANE

PRE-OP

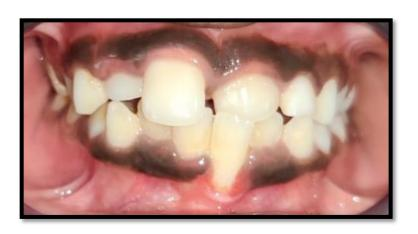

MID OP:

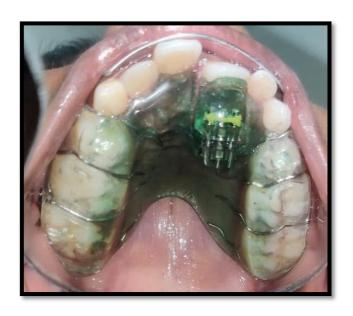

POST OP

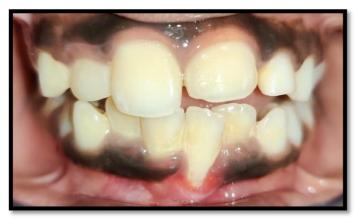

# SPACE MAINTAINER IN 65

# PRE-OP:

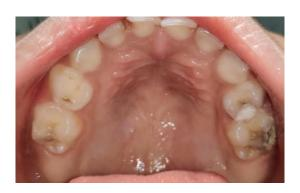

# POST-OP:

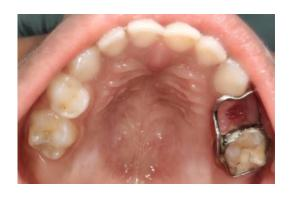

# SUPER NUMERARY (MESIODENS) EXTRACTION

# PRE-OP:

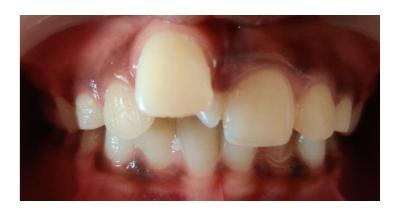

# POST-OP:

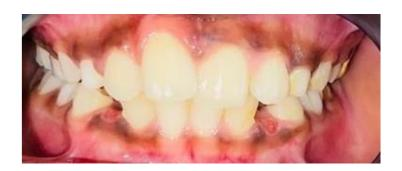

#### BAND AND LOOP SPACE MAINTAINER

Pre- op

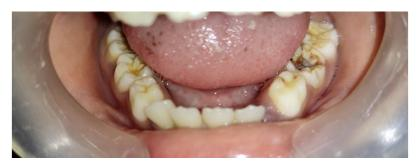

Post-op

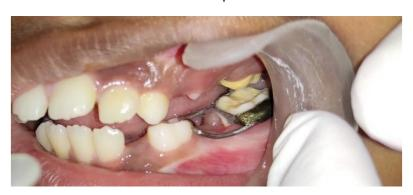

#### CROWN AND LOOP SPACE MAINTAINER

Pre-op Post-op

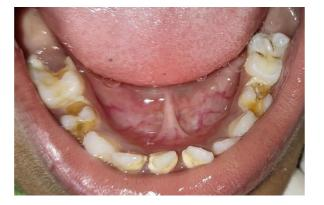

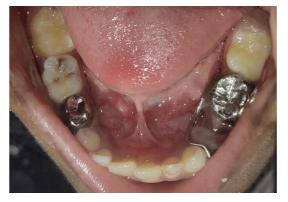

# LINGUAL ARCH SPACE MAINTAINER Pre-op

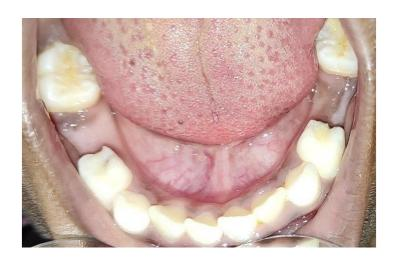

Post-op

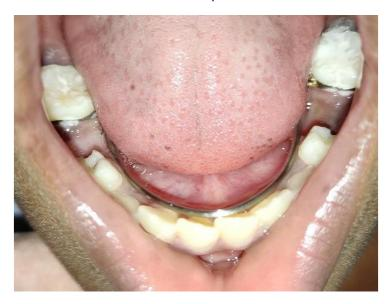

#### ELLIS CLASS III TRAUMA IN 11

Pre-op

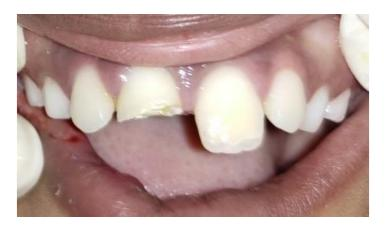

Inter-op

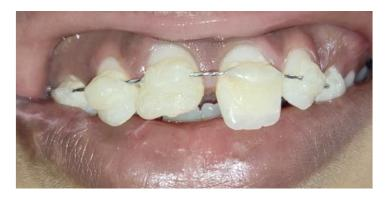

Post-op

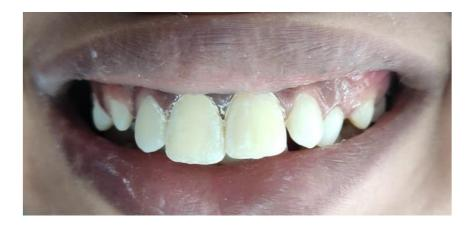

#### CLINICAL IMAGES PULPECTOMY & SS CROWN

#### PRE- OPERATIVE

LEFT LATERAL VIEW

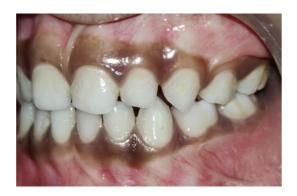

RIGHT LATERAL VIEW

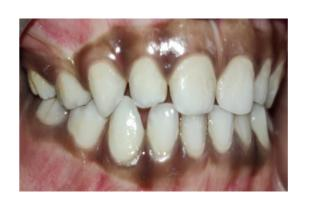

FRONTAL VIEW

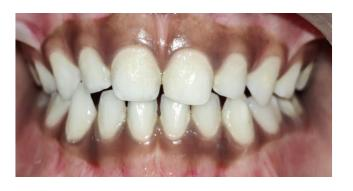

LOWER OCCLUSAL VIEW

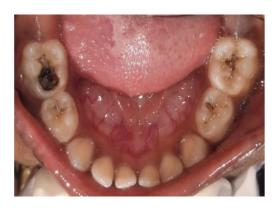

UPPER OCCLUSAL VIEW

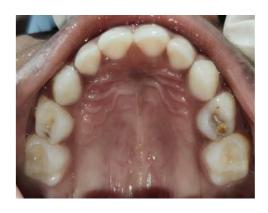

#### POST OPERATIVE

LEFT LATERAL VIEW

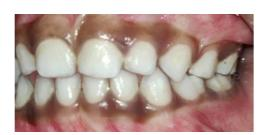

RIGHT LATERAL VIEW

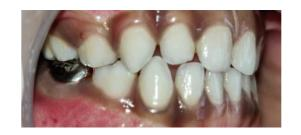

FRONTAL VIEW

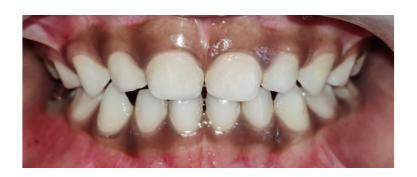

LOWER OCCLUSAL VIEW

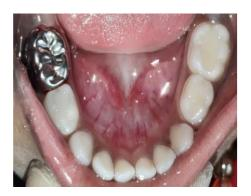

UPPER OCCLUSAL VIEW

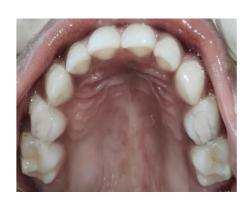

# RADIOGRAPHIC IMAGES PRE-OPERATIVE 85 REGION

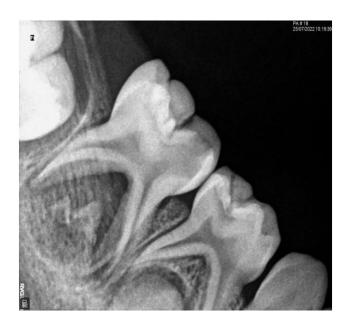

# INTRA OPERATIVE (WORKING LENGTH X RAY – 85 REGION)

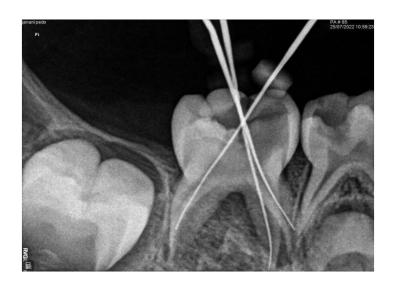

# (OBTURATION X RAY – 85 REGION)

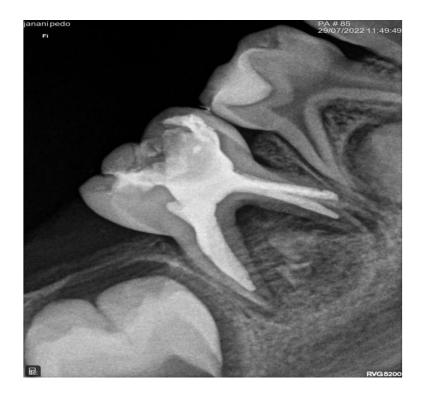

# POST OPERATIVE RADIOGRAPH AFTER SS CROWN

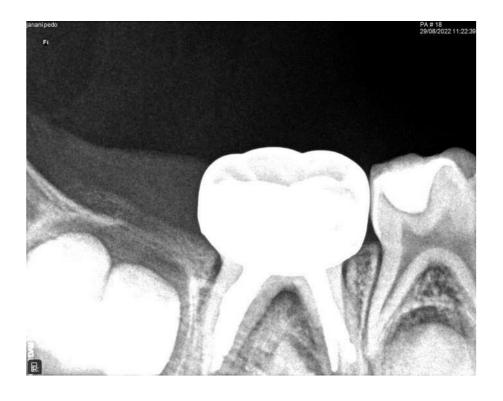

# ROOT CANAL TREATMENT – 36

PRE – OPERATIVE

WORKING LENGTH

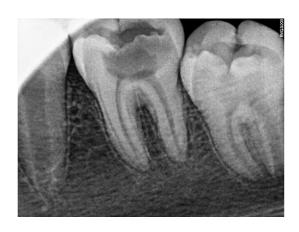

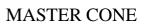

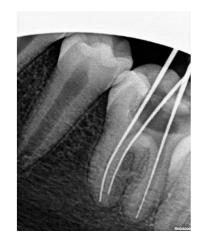

OBTURATION

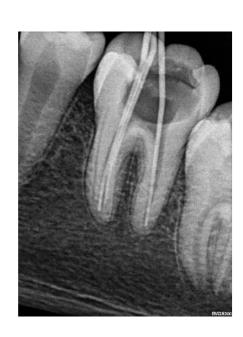

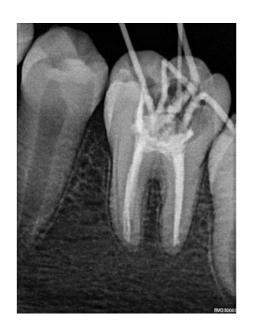

# ENTRANCE FILLING

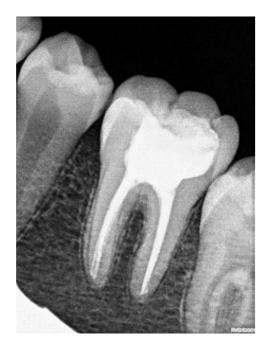

# SS CROWN

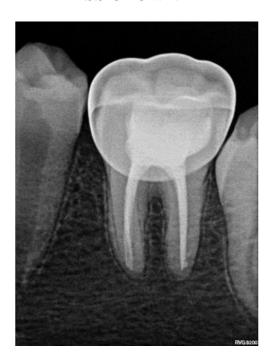

#### MUCOCELE EXCISION IN LOWER LIP

Pre-op

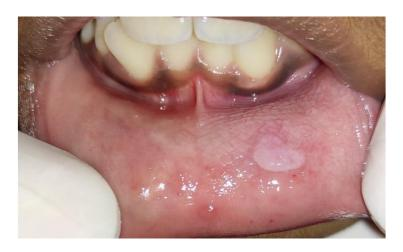

Inter-op

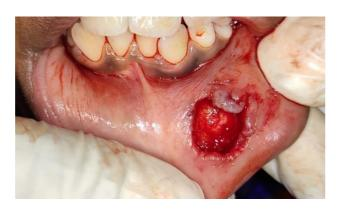

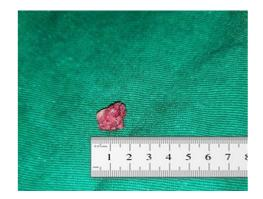

Post-op

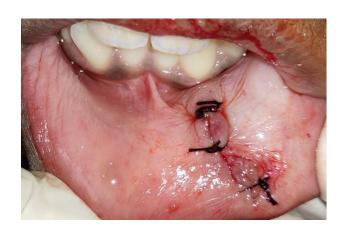

#### REVIEW

